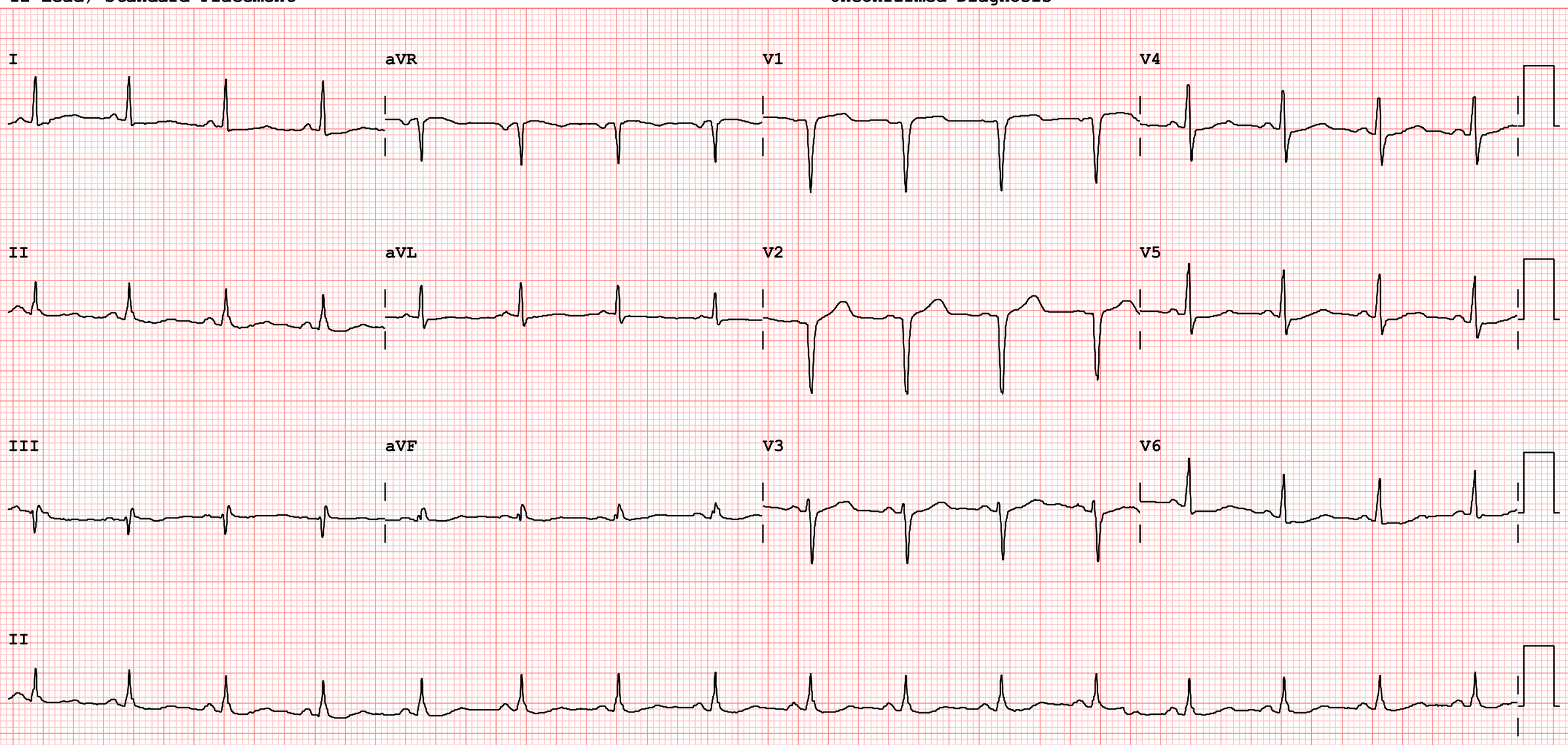
KANTAM RAVIKIRAN 28/06/2022 10:09:02

55 Years Male SRINIVASA HEART CENTRE,HNK,WGL.

Rate	94	. SINUS RHYTHM	normal P axis, V-rate 50- 99
RR	638	. ANTEROSEPTAL INFARCT, OLD	Q >40mS, V1-V2
PR	127		
QRSD	79		
QT	341		
QTcB	427		
QTcF	396		
--AXIS--			
P	41		
QRS	33		
T	71		

- ABNORMAL ECG -

12 Lead; Standard Placement Unconfirmed Diagnosis



Device: Speed: 25 mm/sec Limb: 10 mm/mV Chest: 10.0 mm/mV F 60~ 0.15-150 Hz 100B CL P?